Pineoblastoma, WHO grade IV



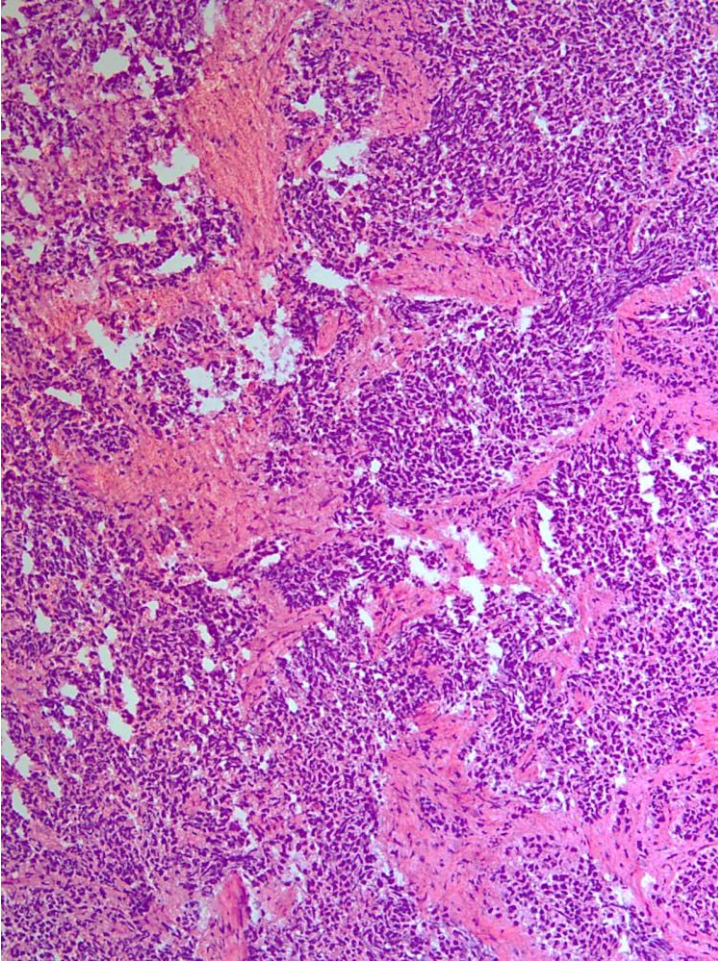

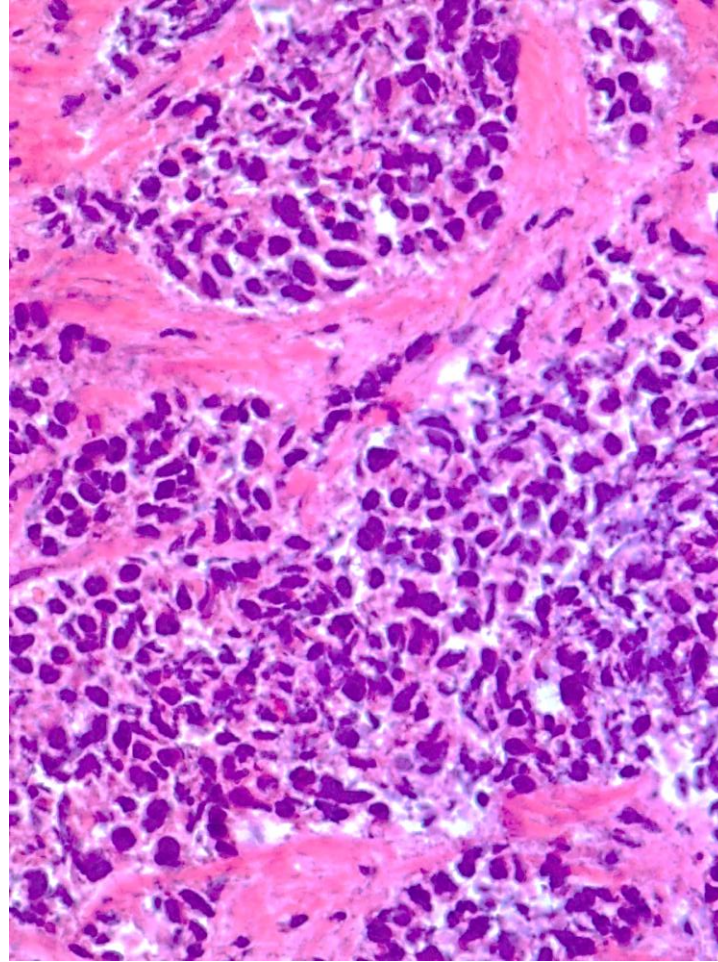

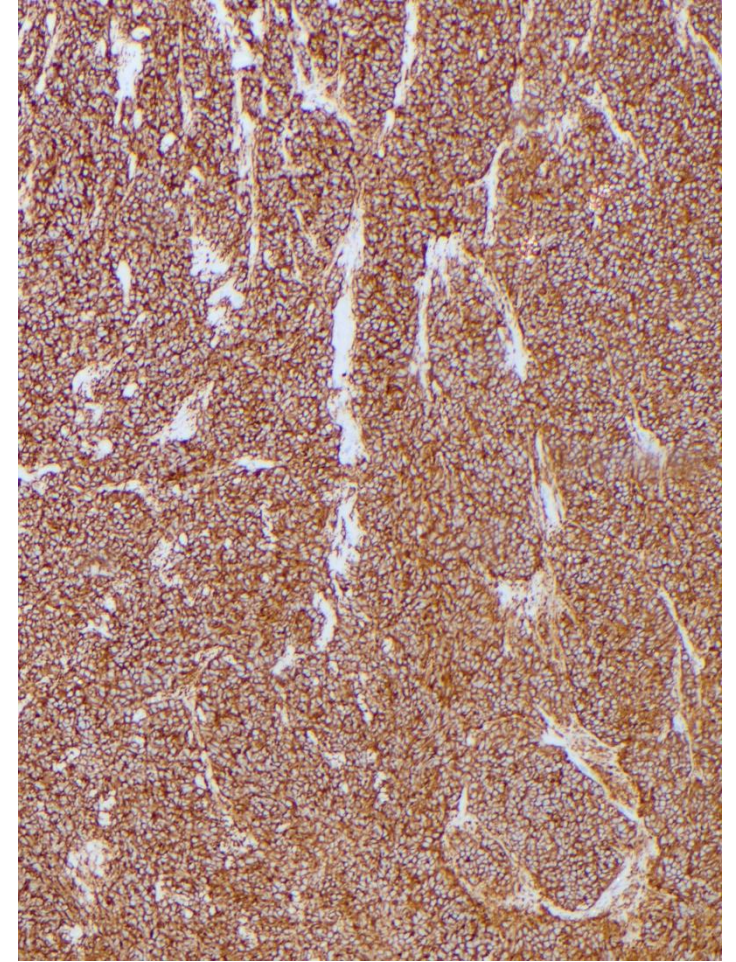

Composed of malignant small blue tumor cells with high N/C ratio, hyperchromatic nuclei, and frequent mitoses and apoptotic bodies.

synaptophysin