Mature teratoma, pineal region



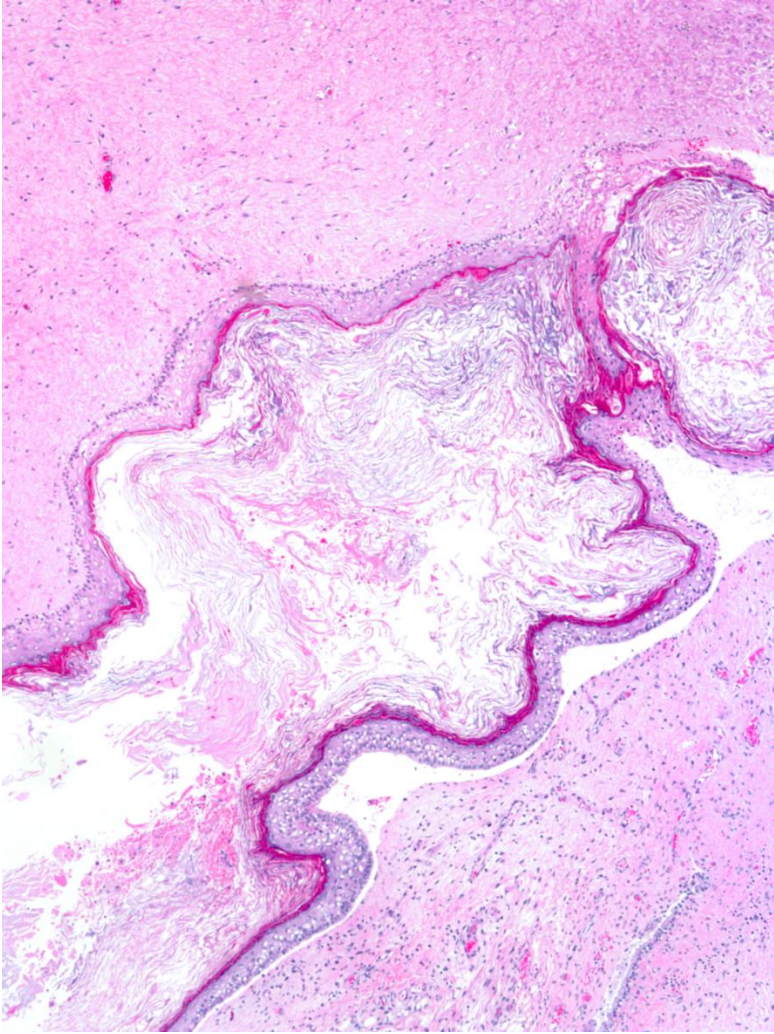

Cystic space lined by keratinized
squamous epithelium



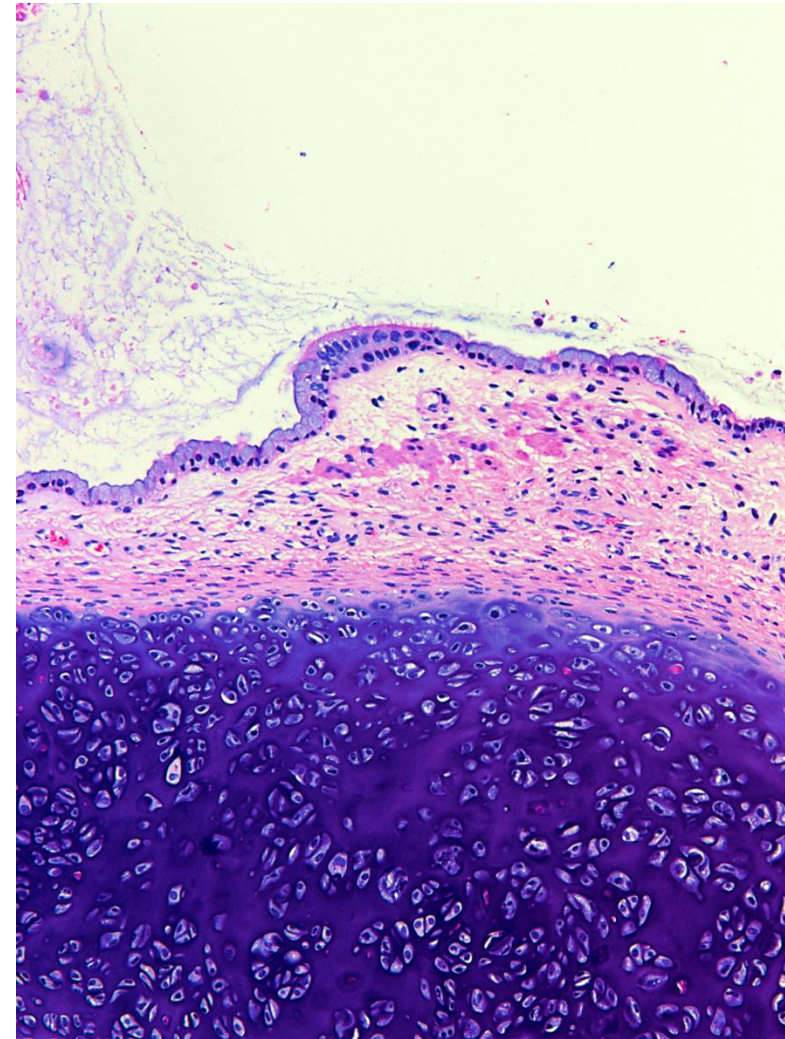

Respiratory –type epithelial lining with underlying cartilage



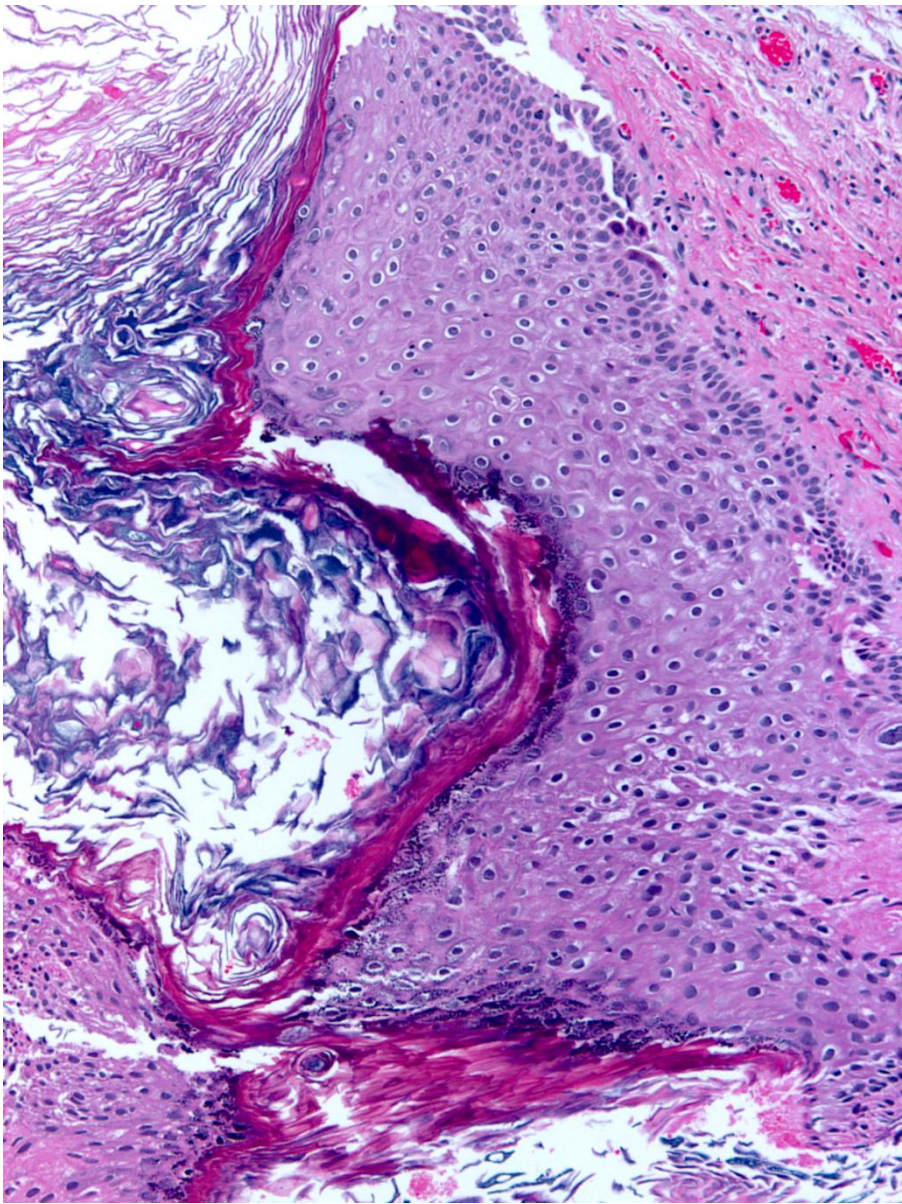

Abundant laminar keratin debris



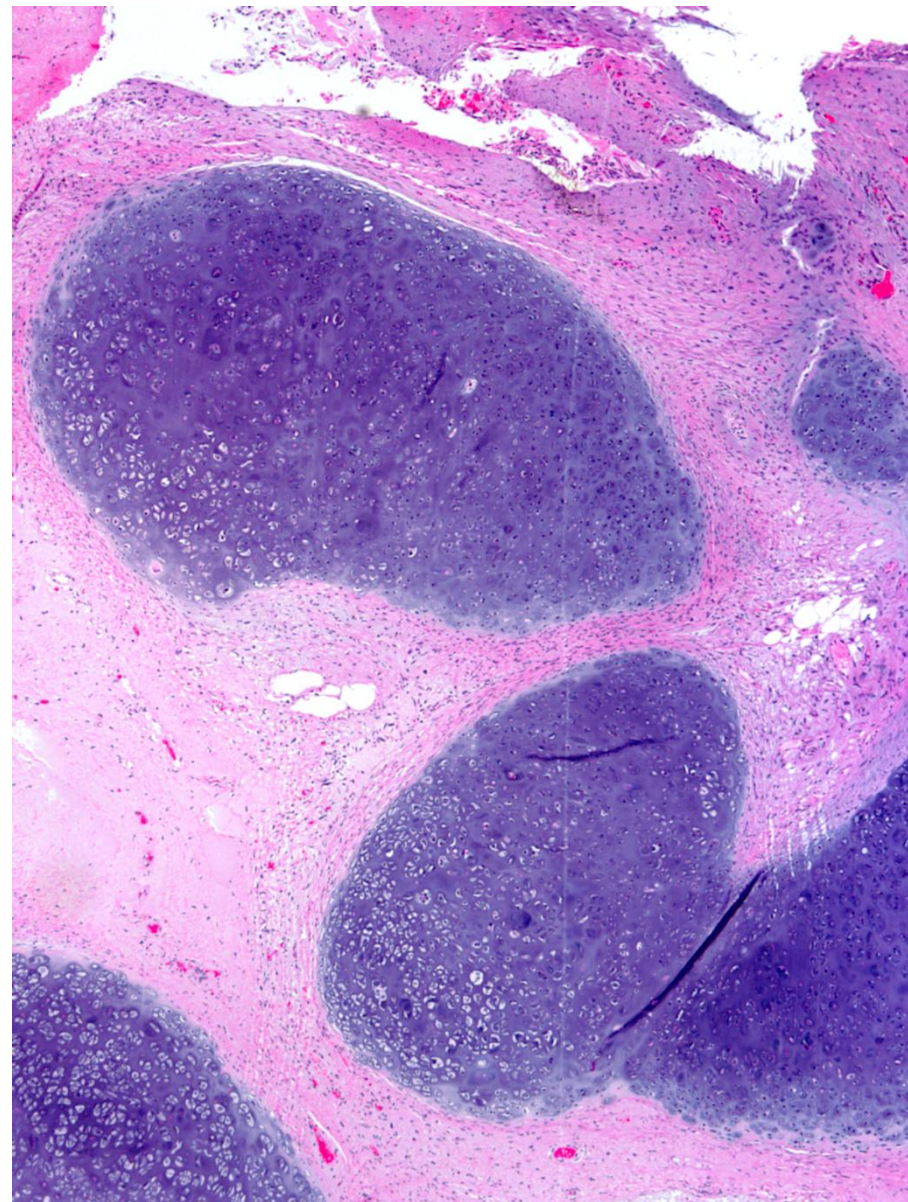

Islands of mature cartilage



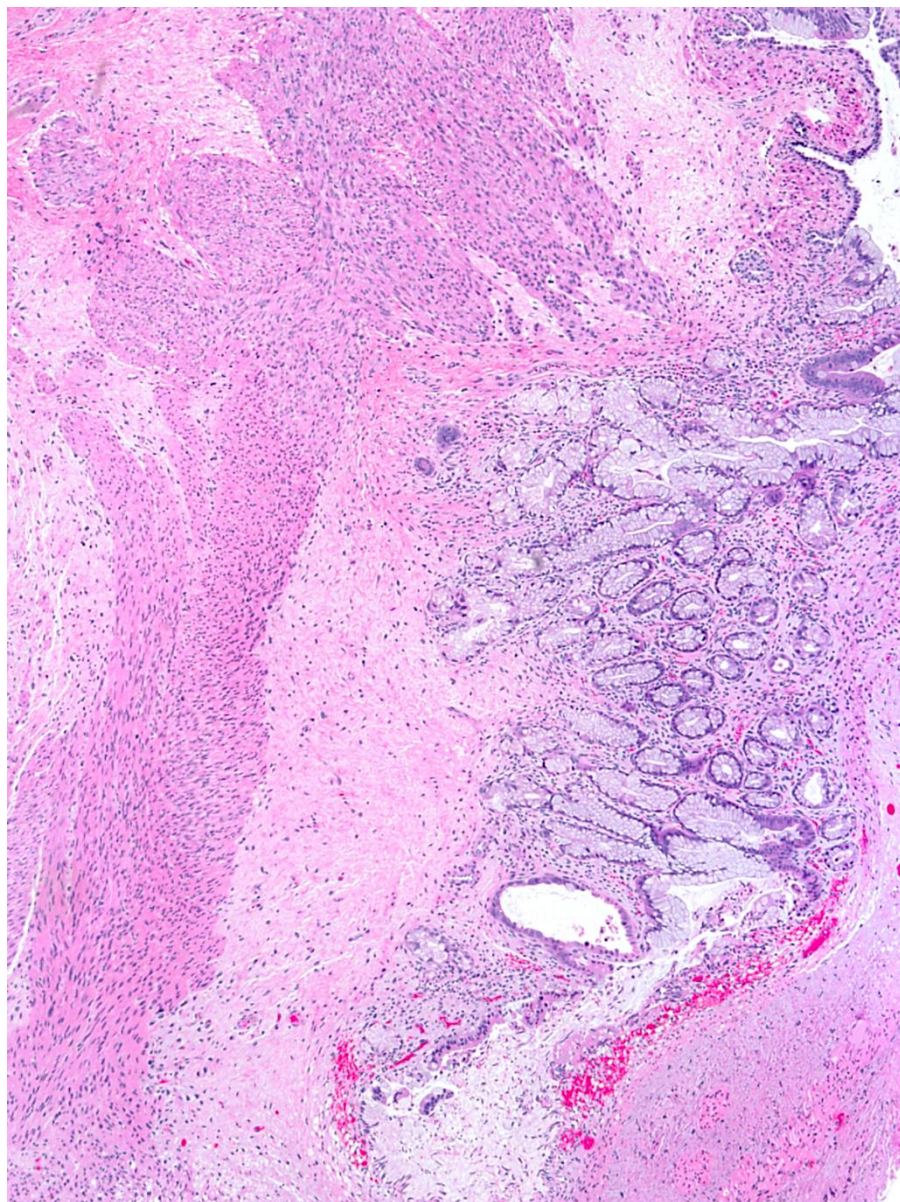

Intestinal mucosa –like component



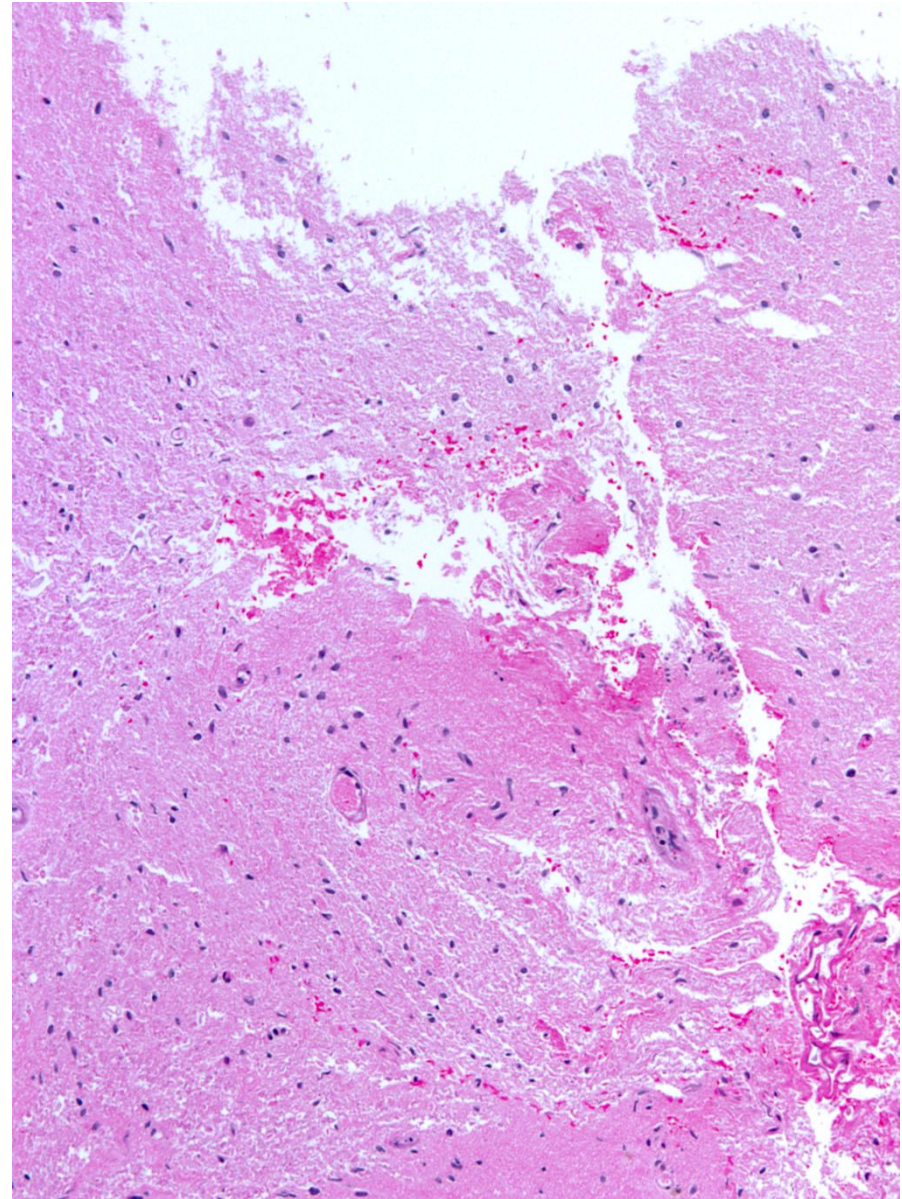

Brain-like tissue